SAJCRR

Southeast Asian Journal of Case Report and Review

Volume - 9, Issue - 2, Year - 2022 (www.sajcrr.com)

Southeast Asian Journal of Case Report and Review is a Peer-reviewed, International medical journal Published by the Association of Health Professionals. It will publish 04 issues per year will publish a research paper prepared by Health Professional.

Journal will Give Preference to Case Report and Review Article

Aim and Scope

The aim and commitment of the journal is to publish a research-oriented manuscript on significant issues in all the subjects and areas of Medical Science more...

Call for paper

We cordially invite faculty, researchers, and scholars to submission of your valuable contribution to our Upcoming issues. It is a double-blind, peer-review, and Open Access (OA) journal and accepts manuscripts as research papers, review articles, case reports, short communication, etc.

Manuscript Submission Guidelines

To submit your manuscript, first-time users click the Register button from the submission portal. If you are already a registered user, log in as an author and post your manuscript for further peer-review process. Manuscripts submitted for consideration and inclusion in upcoming issues must follow https://www.sajcrr.com/info/author and be submitted by 2024-12-08.

Submit Manuscript

Advertisement

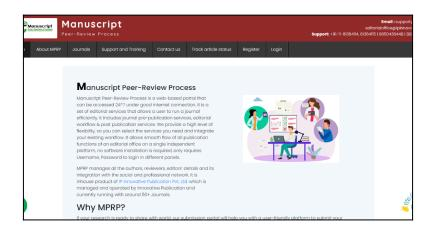

Volume - 9

Issue - 2

Year-2022

CONTENTS

Review Article:

Understanding speech disorders for clinical practice 18-22 *Mahavir Ghiya**

Role of immunohistochemical markers in breast carcinoma and other breast pathologies: A review with a note on recent update 23-29

Ritu Roy, Kali Sankar Bhattacharyya, Asitava Deb Roy*

Original Article:

Comparative analysis of P-POSSUM score at admission and pre-operatively in predicting postoperative mortality in patients undergoing emergency laparotomy *30-34*

Vivek Kumar Roy*, Sukalyan Saha Roy, Mukesh Kumar, Saumya Sinha, Krishna Gopal

Homeopathic medicine as a prophylaxis in today's era 35-38

Pankaj Lathiya*

Case Report:

Submandibular region Schwannoma: A case report 39-42 Rayees Ahmad Sheikh*

Advertisement

